

Figure 1

Select the personnel type. Type last name below.

lapoin

17

14

Patients

- Labbie, Jeannine
- Lackos, Donna
- Lackos, Donna
- Lackos, Donna
- Ladson, David
- Ladson, Jennifer
- Ladson, Nicole
- Laigle, Margaret
- Lambert, Chelsea
- Lambert, Frances
- Lancaster, Betty
- Land, Annie
- Landers, Paul
- Landin, Julie
- Lane, Gwendolyn
- Lane, Audrey
- Lanford, John
- Langley, Emma
- Langley, Martha
- Lapointe, Mark**
- Larry, Pearson
- Lasitter, Sarah

Patient Detail

Title: Mr

First Name: Mark

Last Name: Lapointe

Middle Name: W

SSN: 123-45-6789

DOB: 05/06/1972

MRN: 4825512

Notes

Gender: ☒ Male ☐ Female

Figure 2

Patient:

Alford, Danell
 Barnett, Edna
 Blackwell, Ella
 Carroll, Fay
 Deal, Donna
 Edwards, Shareon
 Gingrass, Richard
 Kelly, Maide
 Lapointe, Mark W
 Pearson, Larry

5551212, 10/06/2000 00:00

Select an exam from the list on the left, assign procedures to the exam from the list below

- CT Scan
- Mammogram 30
- MRI
- Nuclear Med
- Ultrasound
- X-Ray
- ABDOMEN FLAT AND UPRIGHT abdominal series 42
- Acromioclavicular Joint
- Additional views, mammogram
- Ap Chest
- BA ENEMA
- BE W AIR CONTRAST
- Bilateral Ankles
- Bilateral Elbows
- Bilateral Feet
- Bilateral Femurs
- Bilateral Hands
- Bilateral Heels

| Procedures | Status | Date Requested | Status Modified |
|------------------|---------|---------------------|---------------------|
| abdominal series | Pending | 9/26/00 10:41:13 AM | 9/26/00 10:59:49 AM |

46

Exam Detail Patient Detail ICD9 Codes

Request No. 5551212

Req. By ml

Req. Location Outpatient

Referred By Pressly, Jennings Dr

Exam Date 10/6/00

32 12 00 00 AM

Read Date 9/26/00

10:39:35 AM

Clinical Notes
 Stomach Pain

Mark Lapointe

CAPS

INS

10/6/00

Version 2.1.12

Figure 3

Patient

Alford, Darrell
Barnett, Edna
Blackwell, Ella
Carroll, Fay
Deal, Donna
Edwards, Shareon
Gingrass, Richard
Kelly, Maida
Lapointe, Mark W
Pearson, Larry

34

5551212, 10/06/2000 00:00

More>>



One Touch Reporting



Send

ABDOMINAL SERIES: Abdominal series examination demonstrates clear lung fields. The bowel gas pattern is unremarkable with normal definition of the psoas margins. Flank stripes appear well defined. Bony structures are intact as visualized. No evidence of free air accumulation or abnormal bowel gas collection is detected.

Impression: Abdominal series within normal limits.

68

| Procedures | Status | Date Requested | Status Modified |
|---|---------|---------------------|---------------------|
| <input type="checkbox"/> abdominal series | Pending | 9/26/00 10:41:13 AM | 9/26/00 10:59:49 AM |

44

Mark Lapointe

CAPC

NU

10/6/00

Version 2.1.12

Abdomen

- Normal Abdomen
- Normal Abdominal series** - 84
- Small bowel obstruction
- Partial small bowel obstruction
- Ileus
- Probable ileus
- Abdominal Ultrasound
- Abdominal CT
- Abdominal CT Scan

Chest

- Cranial CT
- Extremity CT
- Gastrointestinal
- Genitourinary
- Head and Neck
- Interventional and Vascular
- Lower Extremity
- Mammograms
- MRI
- Nuclear Medicine
- Spine
- Spine CT
- Ultrasound
- Upper Extremity
- Operative Fluoroscopy
- Procedures \ Notes

Editing: Normal Abdominal series

Detail

ABDOMINAL SERIES: Abdominal series examination demonstrates clear lung fields. The bowel gas pattern is unremarkable with normal definition of the psoas margins. Flank stripes appear well defined. Bony structures are intact as visualized. No evidence of free air accumulation or abnormal bowel gas collection is detected.

Impression: Abdominal series within normal limits.

Add New

Sibling Child

Node Color

86

68

87

Figure 1

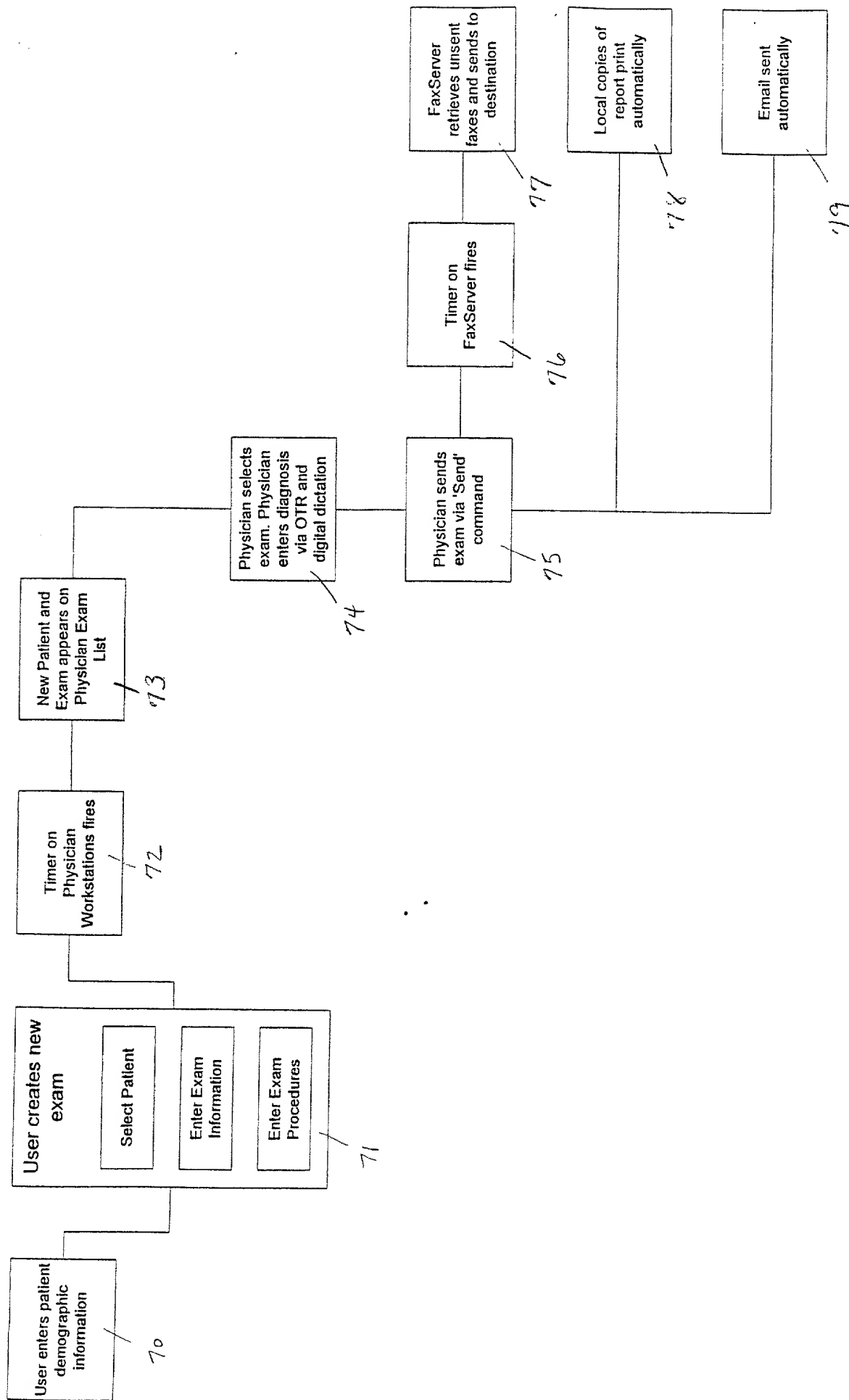

Figure 8